http://www.hh.um.es

ORIGINAL ARTICLE



Open Access

Primary undifferentiated pleomorphic sarcoma in oral-maxillary area: retrospective study and molecular analysis

Yuanhe You^{1,2,3*}, Rongxin Shi^{4*}, Meilu Dai⁵, Zhong Du^{1,2,3}, Zhuowei Tian^{1,2,3},

Guisong Xu^{1,2,3}, Lizhen Wang^{1,3,6}, Yan'an Wang^{1,2,3} and Meng Xiao^{1,2,3}

¹National Clinical Research Center for Oral Disease, ²Department of Oral and Maxillofacial-Head and Neck Oncology, Shanghai Ninth People's Hospital, Shanghai Jiao Tong University, School of Medicine, ³Shanghai Key Laboratory of Stomatology and Shanghai Research Institute of Stomatology, Shanghai, ⁴Department of Stomatology, Tengzhou Central People's Hospital, Tengzhou, Shandong Province, ⁵Department of Orthodontics and Oral Biomedical Engineering Laboratory, Shanghai Stomatological Hospital, Fudan University, Shanghai and ⁶Department of Oral Pathology, Shanghai Ninth People's Hospital, Shanghai Jiao Tong University, School of Medicine, Shanghai Ninth People's Hospital, Central People View Province, Shanghai And ⁶Department of Oral Pathology, Shanghai Ninth People's Hospital, Shanghai Jiao Tong University, School of Medicine, Shanghai, China.

*The first two authors contributed equally to this paper

Summary. Undifferentiated pleomorphic sarcoma (UPS) in oral-maxillary area is rarely reported. Herein, we aimed to investigate the clinical characteristics, treatment strategies, prognosis, and molecular features of the oral-maxillary UPS. In total, 10 cases with primary oral-maxillary UPS were included. The rapidly progressive UPS can easily develop to an advanced and life-threatening stage, especially concerning the complex anatomical structures and spaces in the oral-maxillary area. The final diagnosis for UPS greatly depended on histological findings and immunohistochemistry staining after the exclusion of all possible differential diagnoses. Retrospectively, the treatment strategies for the included cases still referred to those of oral squamous cell carcinoma (OSCC). Statistically, the median overall survival (OS) for all the included cases was 7.75 months (range: 5-17 months). Comparatively, 3 cases had improved OS (median survival: 17 months, range: 17-18 months) and experienced PR/SD with neoadjuvant chemotherapy (anlotinib). The molecular features were demonstrated by using whole exonic sequencing for 1 included case. Cancer driver gene detection revealed GBP4 as a candidate driver gene for the primary oralmaxillary UPS. Additionally, a missense mutation in gene PIK3CA (p.E545K) was also identified. Our findings could greatly expand the knowledge about

Corresponding Author: Dr. Meng Xiao, Dr. Yan'an Wang, and Dr. Lizhen Wang Shanghai Ninth People's Hospital, Shanghai Jiao Tong University, School of Medicine, Shanghai 200011, China. e-mail: wangya1982@sh9hospital.org; lizhenwang535@hotmail.com; xiaomeng70001@126.com DOI: 10.14670/HH-18-359 primary oral-maxillary UPS, and provide molecular evidences to improve the therapeutic options for primary oral-maxillary UPS.

Key words: Undifferentiated pleomorphic sarcoma, Oral-maxillary area, Retrospective study, Whole exonic sequencing

Introduction

Undifferentiated pleomorphic sarcoma (UPS) has been established as an entity in the WHO-classification of soft tissue sarcoma (STS) since 2002 (Fletcher et al., 2002; Müller-Richter et al., 2008; Fletcher, 2014). UPS is the fourth most common soft tissue sarcoma (STS), most of which occur in the extremities and the trunk of elderly patients (Srinivasamurthy et al., 2016; Moore and Kapila, 2018). The etiology for UPS is unknown, and the clinical features of UPS are not specific (Widemann and Italiano, 2018). Till now, the clinical characteristics and therapeutic experiences of primary UPS are limited, and patients suffering from UPS experience a poor prognosis (Yao and Dai, 2012; Jeong and Kim, 2016).

Accordingly, UPS in the head and neck area is relatively rare, with an incidence ranging from 4% to 10% (Patel et al., 2001; Bentz et al., 2004). The most frequently involved sites are neck and parotid glands, followed by scalp, face, anterior skull base and orbit (Patel et al., 2001; Bentz et al., 2004). Primary UPS involving the oral-maxillary area is rarely reported, and the clinical outcomes for patients with oral-maxillary



UPS seem to be extremely poor. In this study, we managed to collect the primary oral-maxillary UPS treated in our department, retrospectively. The clinicopathological characteristics and treatment strategies for the included UPS patients were summarized and analyzed. Also, the molecular features were investigated by using whole exonic sequencing (WES) for 1 included case.

Materials and methods

Patients

Retrospectively, we reviewed and collected the UPS patients who were pathologically diagnosed and experienced multidisciplinary treatment between 2015 and 2020 at the Department of Oral Maxillofacial-Head and Neck Oncology, Shanghai Ninth People's Hospital. To be included in this study, the following criteria were met for each case: (a) primary/recurrent UPS in the oralmaxillary area; (b) intact medical histories of diagnosis and treatments; (c) intact histopathological data; (d) intact imaging records; (e) follow-up information as complete as possible. The following cases were excluded: (a) the metastasized/secondary UPS involved the oral-maxillary areas; (b) patients with only histopathological biopsy and without subsequent treatments. This study was approved by the Medical Ethics Committee of the Ninth People's Hospital, Shanghai Jiao Tong University School of Medicine (SH9H-2020-T321-1).

The demographic data of the involved patients, including sex, age, primary tumor site, clinical presentation, and previous radiation history, were summarized. The TNM staging for each involved case referred to the American Joint Committee on Cancer (AJCC) Cancer Staging manual for head and neck cancer (8th Edition, 2017). The clinical outcomes for each case were collected and summarized retrospectively from the follow-up information.

Imaging examinations

All patients received enhanced computed tomography (CT) and/or magnetic resonance imaging (MRI) examinations from the skull base to the clavicular level at their primary visit and during follow-up. Chest CT imaging was also performed for each case at the first visit and during follow-up. Representative CT/MRI images were downloaded from the Hospital Information System (HIS) of the hospital.

Microscopic observations

The final pathological reports were presented based on pathologic examinations by using haematoxylin-eosin (HE) and immunohistochemical (IHC) staining. For IHC staining, a routine panel for the diagnosis of malignant tumors was used. IHC staining was performed with primary antibodies against AE1/AE3 (pancytokeratin), CKH (Cytokeratin-high molecular weight), EMA (Epithelial membrane antigen), Vimentin, ki67, INI1 (Integrase interactor 1), CD31, Desmin, MyoD1, and ERG (v-ets erythroblastosis virus E26 oncogene homolog) (Autostainer/Autostainer Plus, DAKO, Denmark).

Whole Exonic Sequencing and Analysis

Genomic DNA was extracted via QIAamp DNA FFPE Tissue Kit (QIAGEN, Germany) from the entire paraffin embedded tissue of case 6. Gene Exonic regions were selected by Agilent SureSelect Human All Exon V6 Kit and library generated according to the manufacturer's instructions (Agilent Technology, USA). DNA library was sequenced on Illumina NovaSeq platform via PE150 protocol (Illumina, USA). About 30G Raw data (300x in depth) were trimmed and mapped to reference genome hg38 using Burrows-Wheeler Aligner (BWA, http://bio-bwa.sourceforge.net/) tool. PCR duplicates were removed using Picard (http://github.com/broadinstitute/picard). Somatic SNP and Indel were discovered according to Genome Analysis Toolkit (GATK, http://software.broadinstitute. org/gatk/) workflow and annotated using ANNOVAR software with Refseq, CLINVAR, COSMIC, dbSNP150 database. Cancer driver gene detection was performed by maftools oncodrive function based on oncodrive CLUST algorithm (http://bitbucket.org/bbglab/ oncodriveclust). Structure variants detection was performed by delly2 and annotated using ANNOVAR with DGV database (http://dgv.tcag.ca). Factera (https://factera.stanford.edu/) was used to detect the gene fusion in the genome. Control-Freec (http://boevalab. com/FREEC/) was used to detect the copy number variation. Microsatellite Instability (MSI) was detected by MSIsensor2 (https://github.com/niu-lab/msisensor2).

Statistical analysis

Statistical analyses were conducted using IBM SPSS Statistics version 20.0 software (IBM Corp., Armonk, NY, USA). The overall survival for the included cases was analyzed by Kaplan-Meier method. A p-value <0.05 was considered statistically significant.

Results

Clinical characteristics of the involved UPS patients

As shown in Table 1, of the 10 included UPS patients, 5 patients were male (median age at diagnosis 46.8 years, range 39-59 years), and 5 patients were female (median age at diagnosis 49.6 years, range 20-79 years). The primary sites included gingiva (4/10), tongue (3/10), buccal mucosa (1/10), palate (1/10), and

maxillary sinus (1/10). Clinically, the most common symptom was the presentation of a rapidly and widely progressive soft-tissue mass. At the time of primary diagnosis, all patients developed tumors at the T3/T4 stage. In addition, no lymph node metastasis or distal metastasis was detected in any of the cases at their primary diagnosis. According to the medical histories of the included patients, 2 patients had records of OSCC history with previous radiation therapy.

Imaging characteristics of the UPS in oral-maxillary area

Imageological diagnosis based on CT and/or MRI was necessary pre-operation. During the preoperative radiological examination, enhanced CT demonstrated a solid mass with malignant characteristics (Fig. 1). Based on the CT images of the included cases, we observed an extensive invasion of UPS to the hard/soft palate, nasal cavity, maxillary sinus, pterygopalatine fossa, skull base,

| Table 1. Clinical features of | f 10 oral-maxillar | y UPS cases. |
|-------------------------------|--------------------|--------------|
|-------------------------------|--------------------|--------------|

| Case | Case Age/Sex Primary Site | | Invasion Range | TNM stage | Previous radiation | |
|------|---------------------------|-------------------|--|-----------|--------------------|--|
| 1 | 45/M | R upper gingiva | R buccal mucosa; R palate; R maxillary sinus | T4N0M0 | No | |
| 2 | 42/M | L tongue | L mouth floor | T3N0M0 | Yes | |
| 3 | 46/F | R lower gingiva | R masticatory muscles; R mouth floor; R parapharyngeal area | T4N0M0 | No | |
| 4 | 63/F | L upper gingiva | L buccal mucosa; L pterygomandibular fold; L maxillary sinus | T4N0M0 | No | |
| 5 | 39/M | L tongue | L mouth floor; L medial pterygoid; L parapharyngeal area | T4N0M0 | No | |
| 6 | 79/F | L buccal area | L maxilla; L Lip; L buccal mucosa; skin | T4N0M0 | No | |
| 7 | 49/M | R tongue | R mouth floor; | T4N0M0 | Yes | |
| 8 | 20/F | R palate | R oropharyngeal area; R buccal mucosa; R maxilla | T4N0M0 | No | |
| 9 | 59/M | L upper gingiva | L maxilla; L pterygopalatine fossa; Skin | T4N0M0 | No | |
| 10 | 40/F | R maxillary sinus | R orbit; R pterygopalatine fossa; | T4N0M0 | No | |

M, male; F, female; R, right; L, left.

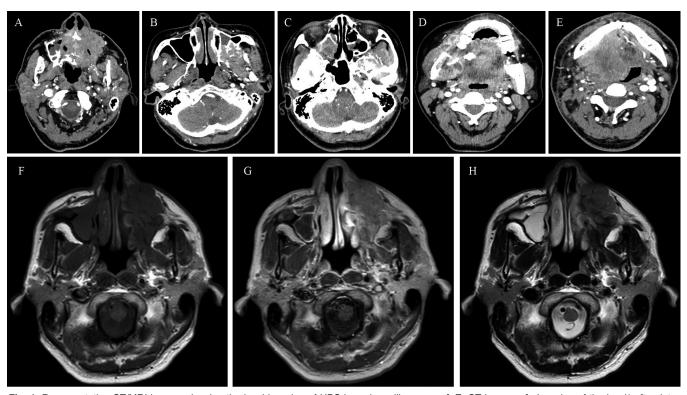

Fig. 1. Representative CT/MRI images showing the local invasion of UPS in oral-maxillary area. A-E. CT images: A. Invasion of the hard/soft palate, nasal cavity, maxillary sinus, and skin (Case 9). B. Invasion of the maxilla and pterygopalatine fossa (Case 4). C. Invasion of the skull base and orbit (Case 10). D. Invasion of the parapharyngeal area, mandible, masticatory muscles, and mouth floor (Case 3). E. Invasion of the tongue base, mouth floor, oropharyngeal area, and carotid sheath (Case 7). F-H. MRI images: F. T1WI (Case 9). G. Contrast-T1WI (Case 9). H. T2WI (Case 9).

orbit, parapharyngeal area, mandible, masticatory muscles, mouth floor, tongue base, oropharyngeal area, and carotid sheath (Fig. 1A-E). As shown in Fig. 1F-H, T2WI MRI and contrast-enhanced MRI confirmed a solid mass with heterogeneous signals and heterogeneous enhancement. Besides, the CT/MRI did not indicate any lymph node metastasis. According to the aggressive clinical symptoms and CT/MRI findings, clinicians were able to recognize this soft-tissue mass as malignant tumor preoperatively.

Histopathological characteristics of the UPS

The final diagnosis for UPS greatly depended on histological findings and immunohistochemistry (IHC) staining (Table 2). The microscopic examination of HEstained sections revealed a malignant neoplasm with numerous spindle-shaped fibroblasts intermingled in fascicles (Fig. 2A). In high powered view, varying amounts of nuclear pleomorphism could be observed (Fig. 2B). IHC analysis demonstrated a negative staining for the epithelial markers (AE1/AE3, CKH, EMA, Fig. 2C-E), and a negative staining for Desmin and MyoD1 (Fig. 2F,G). A positive staining for vimentin was observed for all the included cases (Fig. 2H). Besides, high Ki-67 activity was widely observed (Fig. 2I). Negative INI1 staining excluded the possibility of malignant peripheral nerve sheath tumor (Fig. 2J). Notably, positive CD31 and ERG staining was observed in 5/10 patients (Fig. 2K,L). Excluding all possible differential diagnoses and after discussion by Shanghai Clinical Pathology Reading Conference, the involved cases were eventually diagnosed as UPS.

Treatment and prognosis of the primary UPS in oralmaxillary area

Till now, the therapeutic strategies for UPS in oralmaxillary area have not reached a consensus. Retrospectively, the treatment strategies for the involved cases still referred to those of oral squamous cell carcinoma (OSCC) in our department. The treatment strategies and prognosis outcomes for all the included cases are summarized in Table 3. Five patients accepted neoadjuvant chemotherapy before operation, and 1 of them achieved partial response (PR) for anlotinib. A total of 10 patients underwent extensive resection of the mass (pathological confirmation for the resection

Table 2. Immunohistopathological characteristics for the cases with primary oral-maxillary UPS.

| Case | AE1/AE3 | СКН | EMA | Desmin | MyoD1 | Vimentin | Ki67 | INI1 | CD31 | ERG |
|------|---------|-----|-----|--------|-------|----------|------|------|------|-----|
| 1 | - | - | - | - | - | + | + | - | - | - |
| 2 | - | - | - | - | - | + | + | - | - | - |
| 3 | - | - | - | - | - | + | + | - | + | + |
| 4 | - | - | - | - | - | + | + | - | - | - |
| 5 | - | - | - | - | - | + | + | - | - | - |
| 6 | - | - | - | - | - | + | + | - | + | + |
| 7 | - | - | - | - | - | + | + | - | + | + |
| 8 | - | - | - | - | - | + | + | - | + | + |
| 9 | - | - | - | - | - | + | + | - | - | - |
| 10 | - | - | - | - | - | + | + | - | + | + |

-, negative staining; +, positive staining.

Table 3. Treatment strategies and clinical outcomes for the 10 cases with oral-maxillary UPS.

| Case | Neoadjuvant chemotherapy | Surgery | Radiation | Chemotherapy/ Target therapy | Prognosis |
|------|--------------------------|-----------------------------------|-----------|---------------------------------|--------------------------------------|
| 1 | No | Extensive Resection | No | No | Died at 9 m (Recurrence) |
| 2 | No | Extensive Resection + SOND + ALTF | No | Yes | Died at 5 m (Recurrence) |
| 3 | Anlotinib (PR) | Extensive Resection + ALTF | Yes | Yes | Died at 18 m (Metastasis) |
| 4 | No | Extensive Resection | Yes | No | Died at 5 m (Recurrence) |
| 5 | UN (PD) | Extensive Resection + RN+ PMMF | Yes | Yes | Died at 5 m (Recurrence) |
| 6 | MAID (PD) | Extensive Resection + ALTF | No | No | Died at 6.5 m (Metastasis) |
| 7 | No | Extensive Resection + ALTF | Yes | Yes | Died at 6 m (Recurrence) |
| 8 | Anlotinib (SD) | Extensive Resection + ALTF | Yes | Yes | Died at 17 m (Recurrence) |
| 9 | No | Extensive Resection + ALTF | Yes | Yes | Died at 12 m (Recurrence) |
| 10 | Anlotinib (SD) | Extensive Resection + ALTF | Yes | Yes | Died at 17 m (Recurrence + Metastasi |

PR, partial response; PD, progressive disease; SD, stable disease; UN, unknown; SOND, supraomohyoid neck dissection; RD, radical neck dissection; ALTF, Anterolateral thigh flap; PMMF, Pectoralis major myocutaneous flap.

margins as R0), and 2 of them combined with one-stage neck dissection. Soft-tissue reconstructions (ALTF/ PMMF) were performed in 8 cases. Postoperatively, 6 patients were treated with adjuvant intensity-modulated radiotherapy (60-70 Gy beginning within 6 weeks postoperatively) and chemotherapy/target therapy. In addition, case 2 received adjuvant chemotherapy, and case 4 received adjuvant intensity-modulated radiotherapy only (60 Gy beginning at the fourth week postoperatively). Case 1 and case 6 did not accept adjuvant therapy postoperatively.

Generally, the outcomes for the UPS in oralmaxillary area were not encouraging. Statistically, the median survival for all the included cases was 7.75

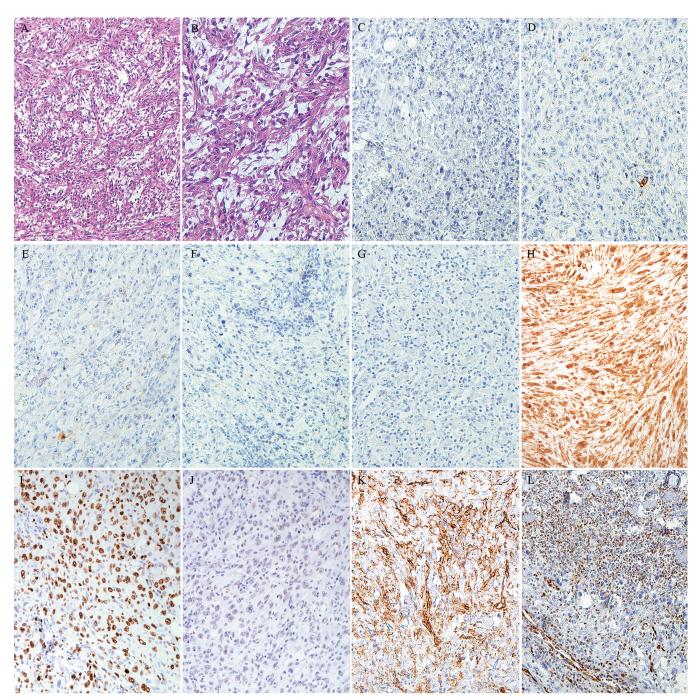

Fig. 2. Representative histopathological images for the UPS in oral-maxillary area. A, B. H&E stained sections: A. 100x. B. 200x. C-L. immunohistopathological characteristics: C. AE1/AE3. D. CKH. E. EMA. F. Desmin. G. MyoD1. H. Vimentin. I. Ki67. J. INI1. K. CD31. L. ERG.

months (range: 5-17 months) (Fig. 3A). Three cases had improved OS (median survival: 17 months, range: 17-18 months) and experienced PR/SD with neoadjuvant chemotherapy (anlotinib) and adjuvant radiotherapy/ chemotherapy compared with other cases (median survival: 6.25 months, range: 5-12 months; p=0.0101; Fig. 3B). Seven cases died from the recurrence of the UPS in head and neck, and 2 cases died from lung metastasis and the subsequent malignant pleural effusions (Fig. 3C-D). In addition, 1 case died from recurrence and lung metastasis (Table 3).

Molecular features of UPS in oral-maxillary area

In this study, we described a rapidly progressive case of UPS originating from the buccal area (who responded poorly to neoadjuvant chemotherapy and died from lung metastasis, Fig. 4A) and analyzed its mutation variations (Fig. 4B). In total, we detected 739,096 SNVS (single nucleotide variants), 113,934 INDELs (insertion or deletion), 27, 514 SVs (structure variant), and 90 gene fusions (Fig. 4B). Cancer driver genes detection revealed GBP4 as a candidate driver gene for the primary oralmaxillary UPS (Fig. 4C). A total of 8 missense mutations were detected in exon 10 of the gene GPB4, including rs561042, rs561037, rs608339, rs1142890, rs1142889, rs1142888, rs1142886, and rs655260 (Fig. 4D). We also identified a missense mutation in gene PIK3CA (rs104886003, Fig. 4E). The WES data revealed a high TMB (tumor mutation burden, 152.01) in the detected case (Fig. 4F). Comparatively, the MSI (microsatellite instability) rate of the case was detected as MSI-L/MSS (microsatelite instability-low/microsatelite instability-stable, Fig. 4G).

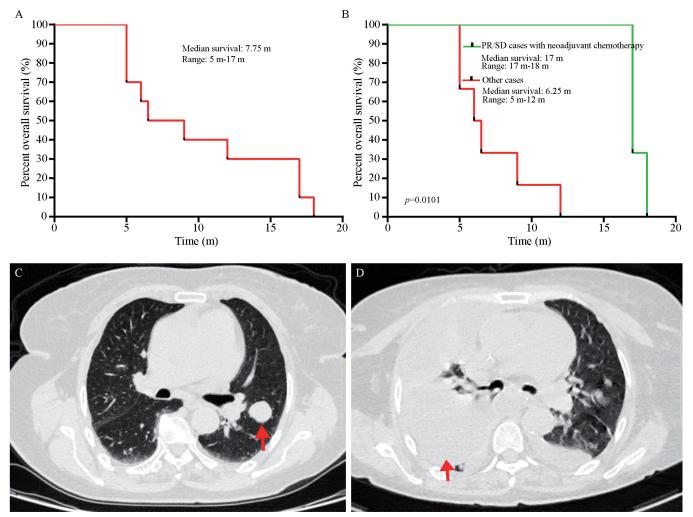

Fig. 3. Prognosis analysis of the UPS cases in oral-maxillary area. A. Analysis of overall survival for all the involved cases. B. Analysis of overall survival stratified by the response of neoadjuvant chemotherapy. C. Pulmonary nodules indicating lung metastasis (red arrow, Case 10). D. Malignant pleural effusions resulted from lung metastasis of the UPS (red arrow, Case 6).

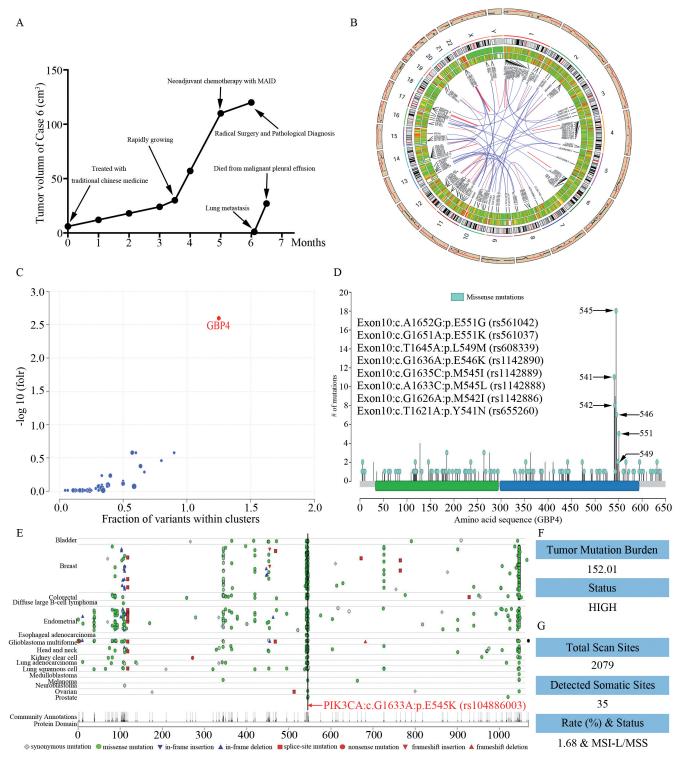

Fig. 4. Medical history and molecular analysis for case 6. A. Medical history for case 6: treatment strategies and disease progression were indicated at each time point by black arrows. B. Circos plot summarized all the genetic mutations detected by WES analysis. C. GBP4 was identified as a candidate cancer driver gene. D. Location of the detected mutation sites for GBP4. E. Location of the detected mutation site for PIK3CA. F. Tumor mutation burden analysis. G. Microsatellite instability analysis.

Discussion

In this study, we managed to demonstrate the clinicopathological characteristics and molecular features of primary UPS in the oral-maxillary area for the first time. The rapidly progressive UPS could easily develop to an advanced and life-threatening stage (widespread invasion of soft tissues and bones), especially concerning the complex anatomical structures and spaces in the oral-maxillary area. Comparatively, regional lymph metastasis of UPS was rarely observed. The histopathological diagnosis for UPS greatly depended on the histological examination and extensive IHC markers to differentiate it from other malignant epithelial and mesenchymal tumors (Srinivasamurthy et al., 2016). The main differential diagnoses should be considered and excluded before the eventual diagnosis of UPS, including poorly differentiated carcinoma, melanoma, dedifferentiated liposarcoma, pleomorphic liposarcoma, pleomorphic leiomyosarcoma, myxofibrosarcoma, pleomorphic rhabdomyosarcoma, and malignant peripheral nerve sheath tumor (Patel et al., 2001; Bentz et al., 2004; De Vita et al., 2016; Widemann and Italiano, 2018). Previous studies have demonstrated that UPS is the most common histologic subtype of radiation-associated sarcoma (RAS) (Koyama et al., 2014; Dineen et al., 2015), and 2/10 of the included UPS patients had previous radiation-therapy history. So, radiation-induced UPS could not be ignored for patients with radiation history in the oral-maxillary area.

Accordingly, surgical resection with negative resection margins is still the mainstay of treatment for UPS (Patel et al., 2001; Bentz et al., 2004; Yao and Dai, 2012). In our department, radical resection with negative margins had been performed for the UPS patients. Neck dissection was not regularly recommended for the rare cervical metastasis of UPS patients. When comparing the resected range with the UPS originating from other sites, the wide tissue-defects in the oral-maxillary area could greatly affect the quality of life for the patients. In our department, simultaneous soft-tissue flaps were recommended to reconstruct the composite tissue defects of the oral-maxillary system. Besides, treatment strategies for the oral-maxillary UPS have been developed through collaboration among clinicians within a multidisciplinary team (MDT) in our department. As recurrence was common and 5-year OS was poor for the UPS patients, radiation therapy and (neo)adjuvant chemotherapy were regularly recommended to reduce local and distant recurrence. Herein, considering the poor prognosis of oral-maxillary UPS, MDT treatment strategy was recommended including neoadjuvant/ targeted chemotherapy, radical surgery, adjuvant chemotherapy/targeted therapy, and adjuvant radiation. Comparatively, the prognosis of UPS arising from oralmaxillary area was much poorer when compared with UPS in other regions (Sabesan et al., 2006; Zhu et al., 2018).

Chemotherapy is recommended for the treatment of

these rapidly progressive tumors, but conventional chemotherapy offers limited efficacy, and is often poorly tolerated and associated with significant toxicity (De Vita et al., 2017; Keung et al., 2018). Hence, there is an urgent need to develop new therapies for oral-maxillary UPS. It has been generally acknowledged that angiogenesis plays crucial roles in malignant aggressiveness in a variety of solid tumors (Miyata and Sakai, 2015; Zhang et al., 2018; Mohamed et al., 2019). Microvascular density (MVD) is still measured to evaluate the histopathological angiogenesis in tumors (Miyata and Sakai, 2015). The panvascular endothelial marker CD31 has been widely termed as a relatively sensitive and specific indicator for MVD in tumors (Mohamed et al., 2019). MVD assessed by CD31 has been reported to predict clinical benefit upon bevacizumab (an anti-vascular endothelial growth factor monoclonal antibody) (Bianconi et al., 2020). In this study, positive CD31 staining was observed in 5/10 patients. Comparatively, better responses to the neoadjuvant chemotherapy (anlotinib) were observed for the 3 cases with CD31 positive staining. AnIotinib is a novel, orally administered, multi-target receptor tyrosine kinase inhibitor, which functions by inhibiting tumor angiogenesis and proliferative signaling pathways (Sun et al., 2016). Till now, a series of preclinical and clinical studies have shown that anlotinib is effective and safe in the treatment of multiple solid tumors (Wang et al., 2020). High-dose anotinib combined with epirubicin has been reported to be an effective and safe therapy for STS (Wang et al., 2020). Herein, the efficacy of anlotinib was primarily summarized and proposed in the treatment of oral-maxillary UPS, and well-designed prospective clinical trials should be done to confirm our findings.

Recently, the molecular characterization of UPS originating from other tissues has been demonstrated sporadically (Li et al., 2015; Lewin et al., 2018). Activation of Hedgehog and Notch signaling pathways have been demonstrated in cells with tumor-initiating potential from UPS (Widemann and Italiano, 2018; Amm et al., 2020). Besides, VGLL3 and YAP1 in the Hippo signaling pathway have been shown to be overexpressed in a subset of UPS (Widemann and Italiano, 2018). However, studies on the UPS mutational landscape are rarely conducted. This study was the first to use the WES to detect the gene mutation occurring in the primary oral-maxillary UPS. In the detected UPS case, cancer driver gene detection revealed GBP4 as a candidate driver gene. The GBPs are the members of the guanosine triphosphatase family (GTPases) that are induced by IFN γ and have a role in resistance to pathogens (Tyrkalska et al., 2016). A high expression of GBP1, GBP2, GBP3, GBP4 and GBP5 have been observed to be correlated to more favorable clinical outcomes in colorectal cancer, skin cutaneous melanoma, breast cancer, OSCC, esophageal squamous cell carcinoma, and Kaposi's sarcoma (Britzen-Laurent et al., 2013; Wang et al., 2018). In this study, GBP4 was bioinformatically predicted as a candidate driver gene, indicating that the mutations of GBP4 might play key roles in the oncogenesis of oral-maxillary UPS. Nonetheless, more studies are still needed to investigate the roles of mutated GBP4 in the oncogenesis of UPS in detail. Additionally, a missense mutation in gene PIK3CA (p.E545K) was also identified. Till now, the mutational activation of the PI3K pathway has been demonstrated as a central event in many types of cancer (Beaver et al., 2013). A high frequency of mutations in the PIK3CA gene occur in the "hotspots" located in exon 9 (E542K, E545K) and exon 20 (H1047R), which are oncogenic in a wide variety of human cancers (Kang et al., 2005). Accordingly, PIK3CA E545K cells showed increased proliferation rates in all growth conditions compared with wild-type cells (Beaver et al., 2013). So, the mutation of PIK3CA might greatly contribute to the malignant progression of the primary oral-maxillary UPS, which should be further validated in the future. The WES data revealed a high TMB (tumor mutation burden, 152.01) in the detected case, which has emerged as a promising predictive biomarker for immune checkpoint inhibitor therapy (Alborelli et al., 2020).

In this study, a retrospective analysis for oralmaxillary UPS was conducted and shared. A main limitation of this study was the limited sample size from a single clinical center. Besides, great heterogeneity existed among the neoadjuvant/adjuvant chemotherapies for the included cases. The detailed chemotherapy regimens could not been analyzed and discussed. For molecular analysis, our study was limited by the inclusion of one patient for WES analysis, and also limited by the lack of further molecular and biological validation.

In conclusion, our findings could greatly expand the knowledge about the mutation spectrum and oncogenesis of oral-maxillary UPS, and provide molecular evidence to improve the therapeutic options for UPS patients. Further studies are warranted to validate our discoveries in the oral-maxillary UPS.

Acknowledgements. This work was partially supported by the National Natural Science Foundation of China [No. 81902746, No. 31900947, and No. 81870780]. This work was partially sponsored by Shanghai Sailing Program [19YF1426800].

Competing interests. All the authors declare that they have no competing interests.

References

- Alborelli I., Bratic Hench I., Chijioke O., Prince S., Bubendorf L., Leuenberger L., Leuenberger L.P., Tolnay M., Leonards K., Quagliata L., Jermann P. and Matter M.S. (2020). Robust assessment of tumor mutational burden in cytological specimens from lung cancer patients. Lung Cancer 149, 84-89.
- Amm H.M., DeVilliers P., Srivastava A.R., Diniz M.G., Siegal G.P. and MacDougall M. (2020). Mandibular undifferentiated pleomorphic sarcoma: Molecular analysis of a primary cell population. Clin. Exp.

Dent. Res. 6, 495-505.

- Beaver J.A., Gustin J.P., Yi K.H., Rajpurohit A., Thomas M., Gilbert S.F., Rosen D.M., Ho Park B. and Lauring J. (2013). PIK3CA and AKT1 mutations have distinct effects on sensitivity to targeted pathway inhibitors in an isogenic luminal breast cancer model system. Clin. Cancer Res. 19, 5413-5422.
- Bentz B.G., Singh B., Woodruff J., Brennan M., Shah J.P. and Kraus D. (2004). Head and neck soft tissue sarcomas: a multivariate analysis of outcomes. Ann. Surg. Oncol. 11, 619-628.
- Bianconi D., Herac M., Posch F., Schmeidl M., Unseld M., Kieler M., Brettner R., Müllauer L., Riedl J., Gerger A., Scheithauer W. and Prager G. (2020). Microvascular density assessed by CD31 predicts clinical benefit upon bevacizumab treatment in metastatic colorectal cancer: results of the PassionATE study, a translational prospective Phase II study of capecitabine and irinotecan plus bevacizumab followed by capecitabine and oxaliplatin plus bevacizumab or the reverse sequence in patients in mCRC. Ther. Adv. Med. Oncol. 12, 1758835920928635.
- Britzen-Laurent N., Lipnik K., Ocker M., Naschberger E., Schellerer V., Croner R., Vieth M., Waldner M., Steinberg P., Hohenadl C. and Stürzl M. (2013). GBP-1 acts as a tumor suppressor in colorectal cancer cells. Carcinogenesis 34, 153-162.
- De Vita A., Mercatali L., Recine F., Pieri F., Riva N., Bongiovanni A., Liverani C., Spadazzi C., Miserocchi G., Amadori D. and Ibrahim T. (2016). Current classification, treatment options, and new perspectives in the management of adipocytic sarcomas. Onco Targets Ther. 9, 6233-6246.
- De Vita A., Recine F., Mercatali L., Miserocchi G., Spadazzi C., Liverani C., Bongiovanni A., Pieri F., Casadei R., Riva N., Fausti V., Amadori D. and Ibrahim T. (2017). Primary Culture of Undifferentiated Pleomorphic Sarcoma: Molecular Characterization and Response to Anticancer Agents. Int. J. Mol. Sci. 18, 2662.
- Dineen S.P., Roland C.L., Feig R., May C., Zhou S., Demicco E., Sannaa G.A., Ingram D., Wang W.L., Ravi V., Guadagnolo A., Lev D., Pollock R.E., Hunt K., Cormier J., Lazar A., Feig B. and Torres K.E. (2015). Radiation-associated undifferentiated pleomorphic sarcoma is associated with worse clinical outcomes than sporadic lesions. Ann. Surg. Oncol. 22, 3913-3920.
- Fletcher C. (2014). The evolving classification of soft tissue tumours an update based on the new 2013 WHO classification. Histopathology 64, 2-11.
- Fletcher C.D., Vandenberg E. and Molenaar W. (2002). Pleomorphic malignant fibrous histocytoma/undifferentiated high grade pleomorphic sarcoma. In: The WHO classification of tumors of soft tissue and bone. IARC press. Lyon. p 120.
- Jeong C.Y. and Kim C.S. (2016). Undifferentiated pleomorphic sarcoma of the vocal fold. Ear Nose Throat J. 95, E12-e14.
- Kang S., Bader A.G. and Vogt P.K. (2005). Phosphatidylinositol 3kinase mutations identified in human cancer are oncogenic. Proc. Natl. Acad. Sci. USA 102, 802-807.
- Keung E.Z., Lazar A.J., Torres K.E., Wang W.L., Cormier J.N., Ashleigh Guadagnolo B., Bishop A.J., Lin H., Hunt K.K., Bird J., Lewis V.O., Patel S.R., Wargo J.A., Somaiah N. and Roland C.L. (2018). Phase II study of neoadjuvant checkpoint blockade in patients with surgically resectable undifferentiated pleomorphic sarcoma and dedifferentiated liposarcoma. BMC Cancer 18, 913.
- Koyama T., Kobayashi T., Maruyama S., Abé T., Swelam W.M., Kodama Y., Hoshina H., Takagi R., Hayashi T. and Saku T. (2014). Radiation-induced undifferentiated high-grade pleomorphic sarcoma

[malignant fibrous histiocytoma] of the mandible: report of a case arising in the background of long-standing osteomyelitis with a review of the literature. Pathol. Res. Pract. 210, 1123-1129.

- Lewin J., Garg S., Lau B.Y., Dickson B.C., Traub F., Gokgoz N., Griffin A.M., Ferguson P.C., Andrulis I.L., Sim H.W., Kamel-Reid S., Stockley T.L., Siu L.L., Wunder J.S. and Razak A.R.A. (2018). Identifying actionable variants using next generation sequencing in patients with a historical diagnosis of undifferentiated pleomorphic sarcoma. Int. J. Cancer 142, 57-65.
- Li B., Li L., Li X., Wang Y., Xie Y., Liu C. and Li F. (2015). Undifferentiated pleomorphic sarcoma with co-existence of KRAS/PIK3CA mutations. Int. J. Clin. Exp. Pathol. 8, 8563-8567.
- Miyata Y. and Sakai H. (2015). Reconsideration of the clinical and histopathological significance of angiogenesis in prostate cancer: Usefulness and limitations of microvessel density measurement. Int. J. Urol. 22, 806-815.
- Mohamed S.Y., Mohammed H.L., Ibrahim H.M., Mohamed E.M. and Salah M (2019). Role of VEGF, CD105, and CD31 in the prognosis of colorectal cancer cases. J. Gastrointest. Cancer 50, 23-34.
- Moore C.A. and Kapila A. (2018). Undifferentiated pleomorphic sarcoma after pirfenidone use: A case report. Perm. J. 22, 17-116.
- Müller-Richter U.D., Kohlhof J.K., Reichert T.E. and Roldán J.C. (2008). Undifferentiated pleomorphic sarcoma of the orbital region. Br. J. Oral Maxillofac. Surg. 46, 325-327.
- Patel S.G., Shaha A.R. and Shah J.P. (2001). Soft tissue sarcomas of the head and neck: an update. Am. J. Otolaryngol. 22, 2-18.
- Sabesan T., Xuexi W., Yongfa Q., Pingzhang T. and Ilankovan V (2006). Malignant fibrous histiocytoma: outcome of tumours in the head and neck compared with those in the trunk and extremities. Br. J. Oral Maxillofac. Surg. 44, 209-212.
- Srinivasamurthy B.C., Kulandaivelu A.R., Saha K. and Saha A. (2016). Primary undifferentiated pleomorphic sarcoma of the breast in a young female: a case report. World J. Surg. Oncol. 14, 186.
- Sun Y., Niu W., Du F., Du C., Li S., Wang J., Li L., Wang F., Hao Y., Li C. and Chi Y (2016). Safety, pharmacokinetics, and antitumor

properties of anlotinib, an oral multi-target tyrosine kinase inhibitor, in patients with advanced refractory solid tumors. J. Hematol. Oncol. 9, 105.

- Tyrkalska S., Candel S., Angosto D., Gómez-Abellán V., Martín-Sánchez F., García-Moreno D., Zapata-Pérez R., Sánchez-Ferrer Á., Sepulcre M.P., Pelegrín P. and Mulero V. (2016). Neutrophils mediate *Salmonella typhimurium* clearance through the GBP4 inflammasome-dependent production of prostaglandins. Nat. Commun. 7, 12077.
- Wang Q., Wang X., Liang Q., Wang S., Xiwen L., Pan F., Chen H. and Li D. (2018). Distinct prognostic value of mRNA expression of guanylate-binding protein genes in skin cutaneous melanoma. Oncol. Lett. 15, 7914-7922.
- Wang Z.M., Zhang S.L., Yang H., Zhuang R.Y., Guo X., Tong H.X., Zhang Y., Lu W.Q. and Zhou Y.H. (2020). Efficacy and safety of anlotinib, a multikinase angiogenesis inhibitor, in combination with epirubicin in preclinical models of soft tissue sarcoma. Cancer Med. 9, 3344-3352.
- Widemann B.C. and Italiano A. (2018). Biology and Management of Undifferentiated Pleomorphic Sarcoma, Myxofibrosarcoma, and Malignant Peripheral Nerve Sheath Tumors: State of the Art and Perspectives. J. Clin. Oncol. 36, 160-167.
- Yao D. and Dai C. (2012). Clinical characteristics of the primary hepatic malignant fibrous histiocytoma in China: case report and review of the literature. World J. Surg. Oncol. 10, 2.
- Zhang Y.Y., Kong L.Q., Zhu X.D., Cai H., Wang C.H., Shi W.K., Cao M.Q., Li X.L., Li K.S., Zhang S.Z., Chai Z.T., Ao J.Y., Ye B.G. and Sun H.C. (2018). CD31 regulates metastasis by inducing epithelialmesenchymal transition in hepatocellular carcinoma via the ITGB1-FAK-Akt signaling pathway. Cancer Lett. 429, 29-40.
- Zhu Y., Hao D., Tang X. and Sun L. (2018). Undifferentiated high-grade pleomorphic sarcoma of ethmoid sinus: a case report and literature review. Braz. J. Otorhinolaryngol. 84, 389-392.

Accepted July 20, 2021